CASE REPORT

Awake fiberoptic intubation in a patient with known difficult airway due to huge thyroid goiter

Faisal Shamim, FCPS¹, Muhammad Yahya, MBBS², Mubasher Ikram, FCPS³

¹Associate Professor; ²Resident

Department of Anesthesiology, Aga Khan University Hospital, Stadium Road, Karachi, (Pakistan) ³Associate Professor & Section Head, Otolaryngology, Department of Surgery, Aga Khan University Hospital, Stadium Road, Karachi, (Pakistan)

Correspondence: Dr Faisal Shamim, Department of Anaesthesiology, Aga Khan University, Stadium Road, Karachi – 74800 (Pakistan); Phine: +923332229440, +922134934294; E-mail: <u>faisal.shamim@aku.edu</u>

ABSTRACT

Thyroid enlargement or goiter has been considered a risk factor for difficulty in airway management during anaesthesia and surgery. Moderate to huge size along with retro-sternal extension makes it an anticipated difficult airway scenario. In this report, we present a case of huge goiter with compression symptoms and patient cannot be intubated by conventional direct laryngoscopy at a district hospital a week ago. CT scan revealed extension of mass into superior mediastinum compressing right brachiocephalic vein and superior vena cava. We successfully performed awake fiberoptic intubation with local/topical anaesthesia of airway. We have discussed the significance of careful approach, planning and preparation in the management of such a case.

Key words: Goiter; Difficult airway; Awake fiberoptic intubation

Citation: Shamim F, Yahya M, Ikram M. Awake fiberoptic intubation in a patient with known difficult airway due to huge thyroid goiter. Anaesth Pain & Intensive Care 2017;21(1):94-97

Received: 18 Dec 2016; Reviewed: 26 Jan 2017; Corrected: 27 Feb 2017; Accepted: 10 Mar 2017

INTRODUCTION

Over 1.9 billion people across the world are at risk of developing thyroid enlargement termed 'goiter'.¹ Prevalence of giant goiter in Pakistan is reported to be 26.08% in patients undergoing thyroid surgery.² Enlarged goiter with compromised airway is an ineradicable risk of difficult airway and hence can lead to airway crisis. Risk of difficult intubation in thyroid surgery is reported to be 11.1%³ hence awake fiberoptic intubation (AFOI) is a successful and safe choice.⁴

Here we are presenting a case of successful airway management with awake fiberoptic intubation in total thyroidectomy for huge goiter. The patient was referred from a district hospital in a distant city to our tertiary care center because of failed conventional direct laryngoscopy & intubation and non-availability of advanced airway equipment & skills.

CASE HISTORY

Sixty-five years old, 59 kg woman presented with a large multinodular goiter to otorhinolaryngology (ENT) clinic. She had this problem for last 10 years with progressive enlargement and history of palpitation. Since last one month, goiter hugely increased with subsequent development of shortness of breath, dysphagia and hoarseness. She was admitted for total thyroidectomy 1 week back in a peripheral hospital of neighbouring province but surgery was deferred, as patient couldn't be intubated despite multiple attempts.

In preopeartive assessment and examination, patient was conscious, co-operative. The neck swelling was $20.5 \times 14.9 \times 11.7$ cm in size extending from lower jaw to sternal notch (Figure 1). The lower limit of the swelling was neither visualized

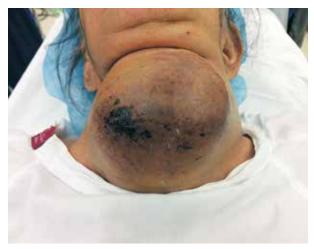

Figure 1: Goiter extending from lower jaw to sternal notch

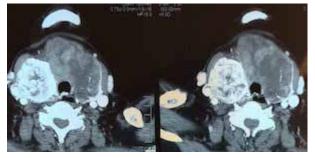

Figure 2-A: CT scan neck and chest

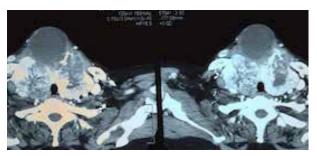

Figure 2-B: CT scan neck and chest

nor palpable. In airway examination, mouth opening was < 2 fingers due to large thyroid mass interfering with mouth opening. Malampatti was grade IV; incisors were protruding, limited neck extension, and severely restricted neck flexion.

Indirect laryngoscopy performed by ENT surgeon revealed immobile right-sided vocal cord. The findings of CT scan neck and chest (Figure 2-A & B) were multiple masses in multinodular goiter with areas of necrosis and fibrosis in both thyroid lobes and isthmus. Largest one was seen in Left lobe measuring 9.5 cm \times 4.9 cm \times 7.9 cm. The mass on right side was seen extending into the superior mediastinum, which was abutting and compressing

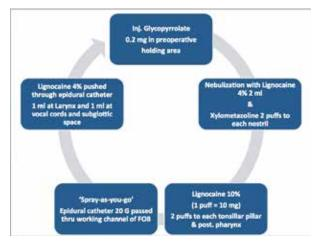

Figure 3: Outlining preparation of topical anesthesia for airway



Figure 4: Tip of the epidural catheter protruding at distal end of fiberoptic bronchoscope for spray-as-you-go technique

right brachiocephalic vein and superior vena cava. The goiter was compressing trachea medially and sternocleidomastoid muscle anteriorly. Laterally these masses were abutting carotid vessels bilaterally and superiorly thyroid cartilage.

So the history of failed intubation just a week back, anticipated difficult mask ventilation and tracheal compression after induction of general anaesthesia fiber optic intubation under topical / regional anaesthesia of airway in a conscious state was planned. Safe dose of lignocaine (5 mg/kg) was calculated. Difficult airway management trolley with rigid bronchoscope and jet ventilation was kept ready. Cardiothoracic surgeon was consulted and requests his availability in operating room for possible hemodynamic collapse. The patient was made aware of the steps involved and written consent was taken. No preoperative sedative / anxiolytic medication was given due to risk of

airway obstruction.

The preparation of topical anaesthesia for airway is outlined in Figure 3. In preoperative holding area, inj. glycopyrrolate 0.2 mg intravenous was given to dry airway mucosa. Then, she was nebulized with 4% lignocaine 2 ml. Xynosine 2 puffs sprayed to each nostril. In operating room standard monitors (ECG, pulse oximeter, and NIBP) were attached, and the baseline vitals were recorded. Invasive arterial line was placed in left radial artery. The operating table was kept in head-up (30°) position. 2 puffs Lignocaine 10% (1 puff=10mg) were sprayed on both tonsillar pillars and posterior pharynx. Reinforced endotracheal tube (ETT) 6.5 mm was loaded on fiberoptic bronchoscope (FOB), which was attached with camera monitor. An epidural catheter 20 G was passed thru injection port of fiberscope for 'spray-as-you-go' technique (Figure 4). Nasal airway was gently passed through left nostril and connected with anaesthetic circuit for 100% oxygen. The FOB was introduced through right nostril and advanced towards nasopharynx, then oropharynx until epiglottis was seen. Slowly progressed into laryngeal opening and here 1 ml 4% lignocaine pushed through epidural catheter. The vocal cords (VC) are visualized and fiberscope further advanced to pass through VC where again 1 ml lignocaine 4% was sprayed over the vocal cords and subglottic space. The FOB was positioned just above the carina and then ETT was railroaded over the fiberscope. The ETT placement was reconfirmed with capnography and then secured. Anaesthetic induction was done with Inj. Propofol 50 mg, fentanyl 150 mcg and atracurium 40 mg.

Total thyroidectomy along with retrosternal extraction of goiter was done successfully. The patient remained hemodynamically stable throughout the procedure. Due to high probability of tracheomalacia associated with long standing history and immobile right vocal cord preoperatively, tracheostomy was done before awakening the patient from anaesthesia. She remained stable in postoperative period and hence discharged from the hospital on 5th day.

DISCUSSION

In some parts of the world, thyroid diseases are common due to deficiency of iodine with an incidence of 10–15% in adult populations.¹ As prevalence of huge goiter is quite significant in our region², there is a serious need to develop a strategy in order to manage patients with huge goiter considering potential airway problems and available options. Anaesthetic management of a patient with goiter depends on the size of the goiter, vascularity, compression on the surrounding organs and sub-sternal extension.

WHO has classified goiter according to the size, according to which Class 0-palpable mass within neck structure and Class I-visible, palpable and undermines the curves and the neckline. Class II is a very large goiter with retrosternal extension that leads to tracheal deviation, compression of trachea and esophagus.⁵ Our patient was class II type. We anticipated difficult airway management in our patient because of multiple factors including reduced mouth opening (inter-incisor distance 1.5 cm), protruding teeth, compression and deviation of trachea from the midline, upper airway obstruction as evident from the pressure symptoms and failed conventional laryngoscopy and intubation.

There are multiple modalities to manage the difficult airway in the patient with thyroid enlargement. Awake tracheostomy under local anaesthesia with huge goiter and poor anatomic landmarks is questionable⁶ Lifting of the thyroid mass or rigid bronchoscopy can only help keep the airway patent. Direct laryngoscopy has no role in this situation. Keeping the clinical symptoms in mind and imaging studies, our patient was in need of an awake fiberoptic intubation. This can prevent conditions like "can't ventilate and can't intubate" scenarios occurring after induction of anesthesia due to a complete tracheal collapse.

Several authors have reported that fiberoptic intubation (FOI) can be achieved with considerable hemodynamic stability under local anesthetic when combined with sedation while producing minimal patient discomfort⁷. Topical anesthesia to the nasal and/or oral mucosa in combination with a method to anesthetize the laryngeal/tracheal structures is the most effective and the most commonly chosen plan.8 Srivastava et al reported a case of 58 years old female with huge goiter, which was successfully intubated with fiberoptic bronchoscope using locosedative technique.⁴ Midazolam and fentanyl was were used for sedation along with 5Loxygen. Topical anaesthesia was achieved via with 2% lignocaine jelly in nostrils, gargles of 2% lignocaine aqueous solution and 4mls of 4% lignocaine nebulization. Lignocaine was also given through drug port of the bronchoscope. We completely avoided sedation to prevent any further airway compromise. One must caution about liberal use of local anaesthetics that is also associated with sudden airway collapse during awake fiber optic intubation.9,10

In conclusion, there is no single best modality for difficult airway management but when it comes to a known failed airway and obvious factors like thyroid enlargement, awake intubation with fiberoptic bronchoscope will be the most suitable choice. Decision should be made after a thorough discussion with the surgeon and the patient.

Acknowledgement: The authors would like to thanks all team

REFERENCES

- 1. Lazarus JH, Delange F. Prevalence of iodine deficiency worldwide. The Lancet. 2004;363:901.
- Ahmed I, Awan ZI, Khan SA, Rasul S, Ishtiaq S. Giant goiter: not common in endemic areas of Pakistan. A 10 years experience. progressive.4:5.
- Amathieu R, Smail N, Catineau J, Poloujadoff MP, Samii K, Adnet F. Difficult intubation in thyroid surgery: myth or reality? Anesth Analg. 2006;103:965-8.
- Srivastava D, Dhiraaj S. Airway management of a difficult airway due to prolonged enlarged goiter using locosedative technique. Saudi J Anaesth.

2013;7:86.

- 5. Bartolek D, Frick A. Huge multinodular goiter with mid trachea obstruction: Indication for fiberoptic intubation. Acta Clin Croat. 2012;51:493–8.
- Chakera A, Van Heerden PV, Van Der Schaaf A. Elective awake intubation in a patient with massive multinodular goiter presenting for radioiodine treatment. Anaesthesia and intensive care. 2002;30:236-9.
- Khetarpal R, Chatrath V, Dhawan A, Attri JP. Regional anesthesia in difficult airway: The quest for a solution continues. Anesth Essays Res

members of operating room 7 (ENT / Head & Neck) for their efforts and clinical support

Conflict of Interest: None declared

Author contribution: This is to certify that the manuscript has been read and approved by all the authors, the requirements for authorship have been met, and each author believes that the manuscript represents honest work.

2016;10:178-83

- Ovassapian A. Fiberoptic Endoscopy and the Difficult Airway. 2nd ed. Philadelphia: Lippincott-Raven Press, 1996
- Woodall NM, Harwood RJ, Barker GL. Complications of awake fibreoptic intubation without sedation in 200 healthy anaesthetists attending a training course. British journal of anaesthesia. 2008;100:850-5.
- 10. Collins SR, Blank RS. Fiberoptic Intubation: An Overview and Update. Respir Care; 2014;59:865-80

Manuscript fee

'Anaesthesia, Pain & Intensive Care' is an open access publication, so is freely available online. The cost on publishing print as well as online editions, and the cost on distribution and especially on foreign mail is increasing day by day. The journal management committee acknowledges the difficulties faced by the authors, but to ensure continuous appearance of the journal, has decided to charge minimal fee from the authors with effect from 01 January 2017 as follows;

- Case Report Fee: Overseas authors: \$50 Inland authors: Rs. 5000.00
- Research Paper Fee: Overseas authors: \$100 Inland authors: Rs. 10000.00

Every manuscript must be accompanied with proof of payment of the prescribed fee. The payment of fee is in no way a guarantee that the manuscript will, by all means, accepted for publishing.

The manuscript fee is non-refundable, regardless whether the paper is accepted for publishing or rejected.

Detailed information about how to transfer the manuscript fee will be sent on request.